

Valderrabano V, Herrera-Pérez M, Santini S, Plaass C, Stukenborg-Colsman C, De Carvalho Neto J, de Cesar Netto C, Godoy-Santos AL, Ferkel E (eds): Forefoot Disorders. Basic Considerations and Treatment Strategies. Basel, Karger, 2024, pp 281–282 (DOI: 10.1159/000540726)

Case 20: Akin Osteotomy

Faisal Alsayel^a Rocio del Pilar Pasache-Lozano^b Jason Ying Choi Chow^c
Victor Valderrabano^d

^aOrthopedic Consultant Department of Orthopedic Surgery, King Fahad Specialist Hospital, Dammam, Saudi Arabia;

^bOrthopaedic Surgery, Foot and Ankle Reconstructive Surgery, Surgery of the Upper Limb, Hospital Angeles Querétaro, Santiago de Querétaro, Mexico; ^cNepean Hospital, Kingswood, NSW, Australia, Greater Sydney Foot and Ankle Research Education Organisation; ^dChairman SWISS ORTHO CENTER Schmerzklinik Basel, Basel, Switzerland

Isolated Hallux Valgus Interphalangeus (Figs. 1 and 2). The deformity was addressed by an Akin Osteotomy with screw Fixation (3.0 Cannulated Compressing Screws, Medartis, Switzerland) (Figs. 3 and 4).



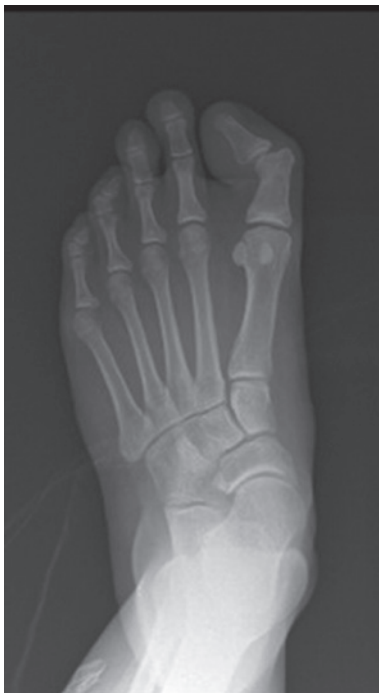

Fig. 1. AP and lateral weight-bearing X-ray showing a hallux valgus interphalangeus.



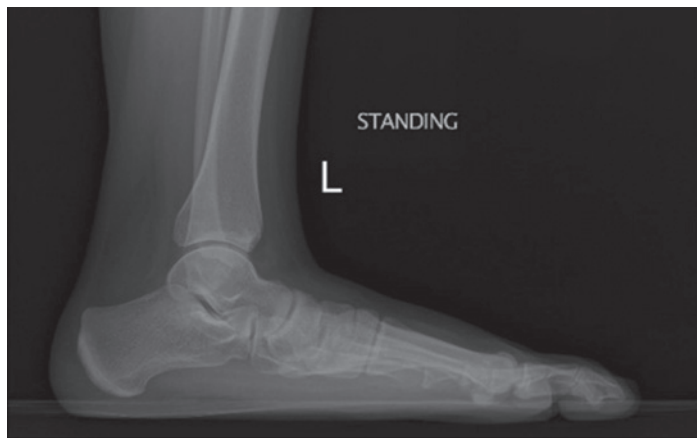

Fig. 2. AP and lateral weight-bearing X-ray showing a hallux valgus interphalangeus.



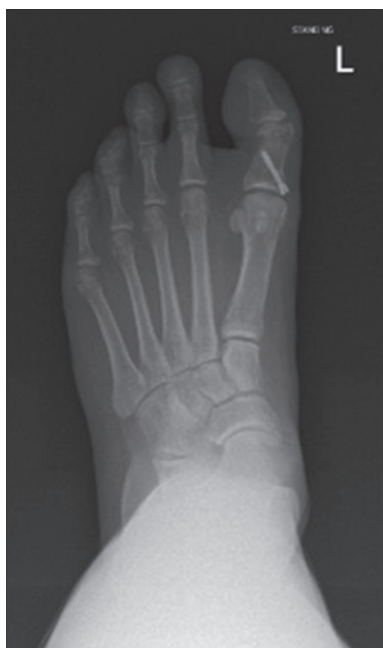

Fig. 3. AP and lateral weight-bearing X-ray showing the achieved correction.



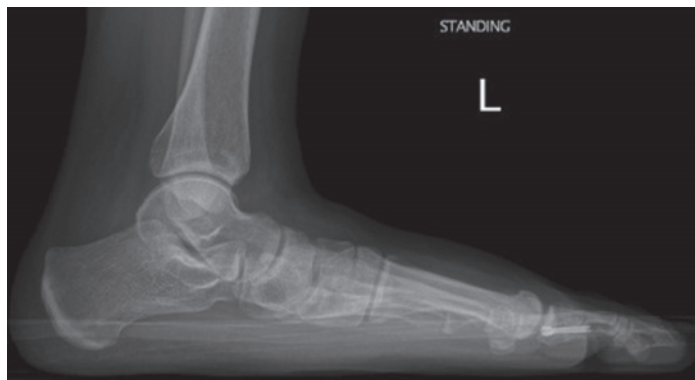

Fig. 4. AP and lateral weight-bearing X-ray showing the achieved correction.

Statement of Ethics

Written informed consent was obtained from patients for publication of the images.

Conflict of Interest Statement

The authors have no conflicts of interest to declare.

Funding Sources

No external funding received.

Author Contributions

Conceptualization: FA, RdPP-L; validation, JYCC; writing – original draft preparation, FA, RdPP-L; writing – review and editing, JYCC, VV.

All authors have read and agreed to the published version of the manuscript.

Victor Valderrabano
SWISS ORTHO CENTER
Schmerzlinik Basel
Hirschgässlein 15, 4010 Basel
Switzerland
vvalderrabano@swissmedical.net